


# A rare clinic in hepatocellular cancer: Metastasis of the nasopharynx

 Fatih Emin Ozturk<sup>1</sup>,  Coskun Ozer Demirtas<sup>2</sup>,  Fuat Jafarov<sup>3</sup>,  Beyza Keskin Ozturk<sup>4</sup>,  Feyza Dilber<sup>5\*</sup>

<sup>1</sup>Department of Gastroenterology, Basaksehir Cam and Sakura City Hospital, Istanbul, Turkiye; <sup>2</sup>Department of Gastroenterology, Marmara University Pendik Training and Research Hospital, Istanbul, Turkiye; <sup>3</sup>Department of Gastroenterology, Medical Park Maltepe Hospital, Istanbul, Turkiye; <sup>4</sup>Department of Histopathology, The Council of Forensic Medicine, Istanbul, Turkiye; <sup>5</sup>Department of Gastroenterology, Bezmialem Vakif University, Istanbul, Turkiye

## Abstract

Hepatocellular cancer (HCC) is the most common primary malignant tumor of the liver. The organs that HCC most commonly metastasizes to are the lungs, intra-abdominal lymph nodes, bones, and adrenal glands. Brain metastases have been reported rarely. Herein, we report a 54-year-old female patient who was diagnosed with cryptogenic cirrhosis by liver biopsy in 2010. Solid lesions were detected on radiological examination during follow-up in 2019. The patient's complaints of severe headache, nausea, and vomiting continued during the follow-up, and imaging was performed. A contrast-enhancing lesion, 2 cm in size, was reported in the left half of the clivus on T1 examination after intravenous contrast administration. A biopsy was performed on the mass extending from the clivus to the nasopharynx. The biopsy concluded that it was an HCC metastasis. Intracranial metastases of HCC have been reported very rarely compared to other extrahepatic sites. HCC cases with intracranial metastases have a poor prognosis. Intracranial metastases should be considered in the differential diagnosis in patients presenting with central nervous system findings.

**Keywords:** Brain metastasis; hepatocellular cancer; malignancy.

## Introduction

Hepatocellular cancer (HCC) is the most common primary malignant tumor of the liver.<sup>[1]</sup> Although it is usually diagnosed at a stage limited to the liver, it can also spread extrahepatically. Extrahepatic involvement has become more frequently observed due to improvements in diagnosis and treatment, as well as increased life expectancy. The organs to which HCC most commonly metastasizes are the lungs, intra-abdominal lymph nodes, bones, and adrenal glands.<sup>[2]</sup> Brain metastases have been reported rarely and are associated with poor prognosis. Here, we present a case of HCC with intracranial metastases presenting with a headache.

**\*The current affiliation of the author:** Department of Gastroenterology, Medicana Hospital, Istanbul, Turkiye

**How to cite this article:** Ozturk FE, Demirtas CO, Jafarov F, Keskin Ozturk B, Dilber F. A rare clinic in hepatocellular cancer: Metastasis of the nasopharynx. *Hepatology Forum* 2025; 6(2):62–64.

**Received:** July 11, 2024; **Revised:** September 29, 2024; **Accepted:** February 06, 2025; **Available online:** February 18, 2025

**Corresponding author:** Fatih Emin Ozturk; Basaksehir Cam ve Sakura Sehir Hastanesi, Gastroenteroloji Klinigi, Istanbul, Turkiye

**Phone:** +90 533 383 16 73; **e-mail:** drfatihemin@gmail.com

 OPEN ACCESS  
This work is licensed under a Creative Commons Attribution-NonCommercial 4.0 International License.

*Hepatology Forum* - Available online at [www.hepatologyforum.org](http://www.hepatologyforum.org)

## Case Report

A 54-year-old female patient was diagnosed with cryptogenic cirrhosis by liver biopsy in 2010. When solid lesions were detected during an ultrasonographic examination performed for screening purposes in 2019, two heterogeneous solid lesions of 8 cm in liver segment 6 and 3 cm in segment 4 were observed in the abdominal magnetic resonance imaging (MRI) performed. The lesions were evaluated as compatible with HCC, and an AFP level of 174 ng/ml was detected. Transarterial chemoembolization (TACE) was performed in April 2020. In June 2020, a 13x8x11 cm T2-weighted lesion in the right lobe of the liver, heterogeneous, containing necrotic areas that did not show contrast enhancement after intravenous contrast agent (IVCA), showing more contrast enhancement than the liver parenchyma in the arterial phase and showing contrast enhancement with the liver parenchyma in the venous phase, was observed in the abdominal MRI. The lesion was evaluated as progressive.

The patient's complaints of severe headache, nausea, and vomiting continued during follow-up, and imaging was performed with cranial MRI and MR venography in November 2020. A contrast-enhancing lesion was reported in the left half of the clivus with a size of 2 cm on T1 examination after IVCA (Fig. 1). A biopsy was performed on the mass extending from the clivus to the nasopharynx, and it was concluded to be an HCC metastasis (Fig. 2).<sup>[3]</sup>

As a result of PET-CT, increased F-18 fluoro-2-deoxy-glucose (FDG) uptake ( $SUV_{max}$ : 3.94) was observed at the level of malignancy in lytic lesions, which were more prominent in the anterior of the right femur neck, posterior in the upper sections of the left iliac bones, and more prominent in the right lateral of the sacrum.

The clinical stage of the patient was evaluated as Barcelona Clinic Liver Cancer terminal stage (D), and pain palliation and supportive treatment were given. In January 2021, the patient presented to the emergency room with complaints of nausea, vomiting, and confusion. Based on the tests performed, the patient was diagnosed with sepsis and multiorgan dysfunction syndrome. Despite the intervention, the patient's vital parameters deteriorated, and the patient passed away.

## Discussion

Intrahepatic and extrahepatic metastases of HCC are frequently reported. Prolongation of expected survival with new treatment methods and the development of imaging methods are among the reasons for the increased detection of extrahepatic metastases. Extrahepatic metastases are most common in the lungs, intra-abdominal lymph nodes, bones,



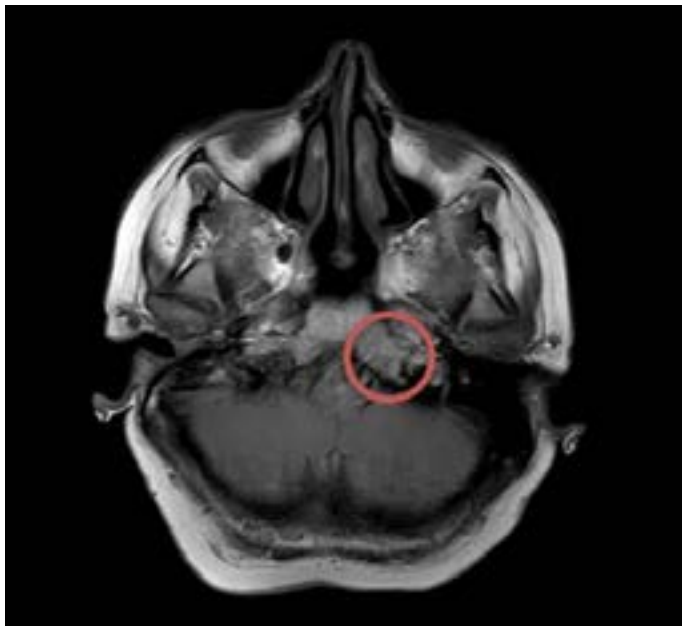

**Figure 1.** Intracranial mass in MRI A 2 cm enhancing lesion in the left half of the clivus is shown in the marked area.

and adrenal glands. Intracranial metastases of HCC have been reported very rarely compared to other extrahepatic sites. Nam et al.<sup>[4]</sup> reported the frequency of brain metastases as 0.6% in a study involving 1351 patients. Feng et al.<sup>[5]</sup> evaluated 141 cases of HCC and found an intracranial metastasis rate of 0.35%.

Clinical presentations in cases with intracranial metastases can include headache, nausea, vomiting, changes in consciousness, seizures, and motor deficits.<sup>[6]</sup> In our case, severe headache was the presenting symptom after TACE. The emergence of neurological symptoms after TACE raises the possibility of lipiodol embolism, which has been reported after TACE in the literature as a differential diagnosis. The advanced stage of primary liver disease and the presence of other extrahepatic metastatic foci have been suggested as factors associated with brain metastases.<sup>[7]</sup>

Considering the cases presented in the literature, similar clinical presentations have been reported. In the studies of Peres et al.<sup>[8]</sup> and Thida et al.<sup>[9]</sup> HCC was diagnosed with a biopsy taken from a hemorrhagic cerebral mass. Shapey et al.<sup>[10]</sup> reported confusion, vision loss, and extremity weakness in two cases. In the study by Zakaria et al.<sup>[11]</sup> intracranial HCC metastasis was diagnosed in a patient with hearing loss, numbness, tingling sensation, and weakness.

HCC cases with intracranial metastases have a poor prognosis. Post-diagnosis survival is reported to be, on average, 3 months.<sup>[4-8]</sup> Survival in untreated cases is measured in weeks. However, comprehensive treatments can prolong survival by up to 12 months.<sup>[12]</sup> Rahatli et al.<sup>[13]</sup> found that the median survival time in HCC cases with brain metastases was 1.6 months. In two patients who received sorafenib and regorafenib, the survival time was 3.9 months and 11.6 months. In our case, survival after the diagnosis of metastasis was five months. Options such as whole-brain radiotherapy (WBRT), stereotactic radiosurgery, and chemotherapy have been suggested for treating cases with intracranial metastases.<sup>[12]</sup> Emergency surgery may be required in cases complicated by intracranial hemorrhage.<sup>[10]</sup> However, the lack of consensus in treatment algorithms creates difficulties in treatment. Despite aggressive treatment, the prognosis remains poor.<sup>[12]</sup>



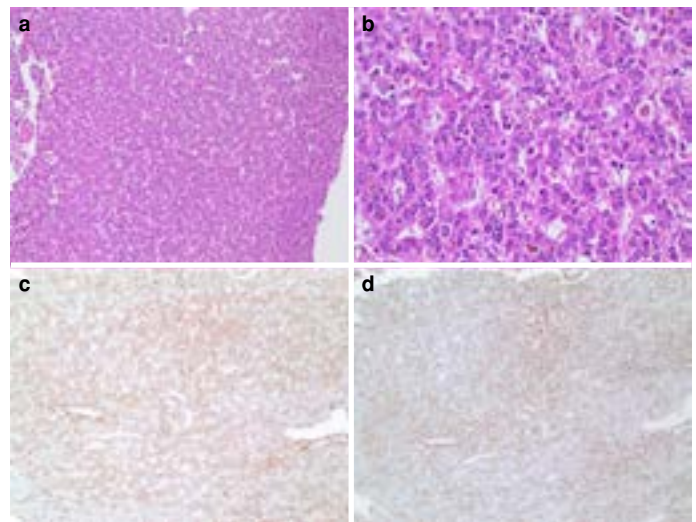

**Figure 2.** Histopathological images of intracranial mass. (a) Neoplastic cells with moderate to abundant amount of granular eosinophilic cytoplasm and vesicular nuclei are arranged in trabecular and pseudoglandular pattern. (b) Neoplastic cells produce bile which is observed in pseudoglandular areas. (c) Positive staining with HepPar1. (d) Positive staining with Arginase1.

## Conclusion

With increased survival, an increase in HCC cases presenting with intracranial metastases can be expected. Intracranial metastases should be considered in the differential diagnosis of patients presenting with central nervous system findings such as altered consciousness, motor deficits, and headaches.

**Author Contributions:** Concept – FEO, FD; Design – FEO, FD, FJ; Supervision – COD, FJ, FD; Materials – FEO, BKO; Data Collection and/or Processing – FEO, FJ, BKO; Analysis and/or Interpretation – COD, FEO; Literature Search – FEO; Writing – FEO, BKO; Critical Reviews – FD, COD.

**Conflict of Interest:** The authors have no conflict of interest to declare.

**Informed Consent:** The verbal consent was obtained from patient.

**Use of AI for Writing Assistance:** Not declared.

**Financial Disclosure:** The authors declared that this study has received no financial support.

**Peer-review:** Externally peer-reviewed.

## References

1. Singal AG, Lampertico P, Nahon P. Epidemiology and surveillance for hepatocellular carcinoma: New trends. *J Hepatol* 2020;72(2):250-261. [CrossRef]
2. Seinfeld J, Wagner AS, Kleinschmidt-DeMasters BK. Brain metastases from hepatocellular carcinoma in US patients. *J Neurooncol* 2006;76(1):93-98. [CrossRef]
3. Fujiwara M, Kwok S, Yano H, Pai RK. Arginase-1 is a more sensitive marker of hepatic differentiation than HepPar-1 and glypican-3 in fine-needle aspiration biopsies. *Cancer Cytopathol* 2012;120(4):230-237. [CrossRef]
4. Nam HC, Sung PS, Song DS, Kwon JH, Yoon DJ, Jang JW, et al. Control of intracranial disease is associated with improved survival in patients with brain metastasis from hepatocellular carcinoma. *Int J Clin Oncol* 2019;24(6):666-676. [CrossRef]
5. Feng JC, He Y, Polychronidis G, Xin J, You S, Xiong J. Incidence, risk factors, and prognosis of patients with hepatocellular carcinoma and brain metastases. *Curr Med Sci* 2024;44(1):180-186. [CrossRef]

6. Choi HJ, Cho BC, Shon JH, Shin SJ, Kim SH, Kim JH, et al. Brain metastases from hepatocellular carcinoma: Prognostic factors and outcome. *J Neurooncol* 2009;91(3):307-313. [\[CrossRef\]](#)
7. Falkson SR, Bhambhani HP, Gephart MH. Hepatocellular carcinoma brain metastases: A single-institution experience. *World Neurosurg* 2020;140:e27-e32. [\[CrossRef\]](#)
8. Peres MFP, Forones NM, Malheiros SMF, Ferraz HB, Stavale JN, Gabbai AA. Hemorrhagic cerebral metastasis as a first manifestation of a hepatocellular carcinoma: Case report. *Arq Neuropsiquiatr* 1998;56(3B):658-660. [\[CrossRef\]](#)
9. Thida C, Pokhrel A, Sun L, Wu R, Jaswani V, Wang JC. Hemorrhagic brain metastasis as an initial presentation of hepatocellular carcinoma in a patient with alcohol-related liver cirrhosis: A case report and review of literature. *J Investig Med High Impact Case Rep* 2022;10:23247096221117788. [\[CrossRef\]](#)
10. Shapey J, Li Y, Gonzales M, Drummond K. Brain metastases from hepatocellular carcinoma in two Caucasian Australian patients. *J Clin Neurosci* 2012;19(10):1442-1445. [\[CrossRef\]](#)
11. Zakaria R, Mubarak F, Khandwala K, Memon A. Skull base metastasis as initial presentation of hepatocellular carcinoma. *Surg Neurol Int* 2023;14:297. [\[CrossRef\]](#)
12. Wang S, Wang A, Lin J, Xie Y, Wu L, Huang H, et al. Brain metastases from hepatocellular carcinoma: Recent advances and future avenues. *Oncotarget* 2017;8(15):25814-25829. [\[CrossRef\]](#)
13. Rahatli S, Oguz A, Abduyev Z, Altundag O. Brain metastasis of hepatocellular carcinoma- single center experience. *Indian J Cancer* 2024;61(2):273-277. [\[CrossRef\]](#)